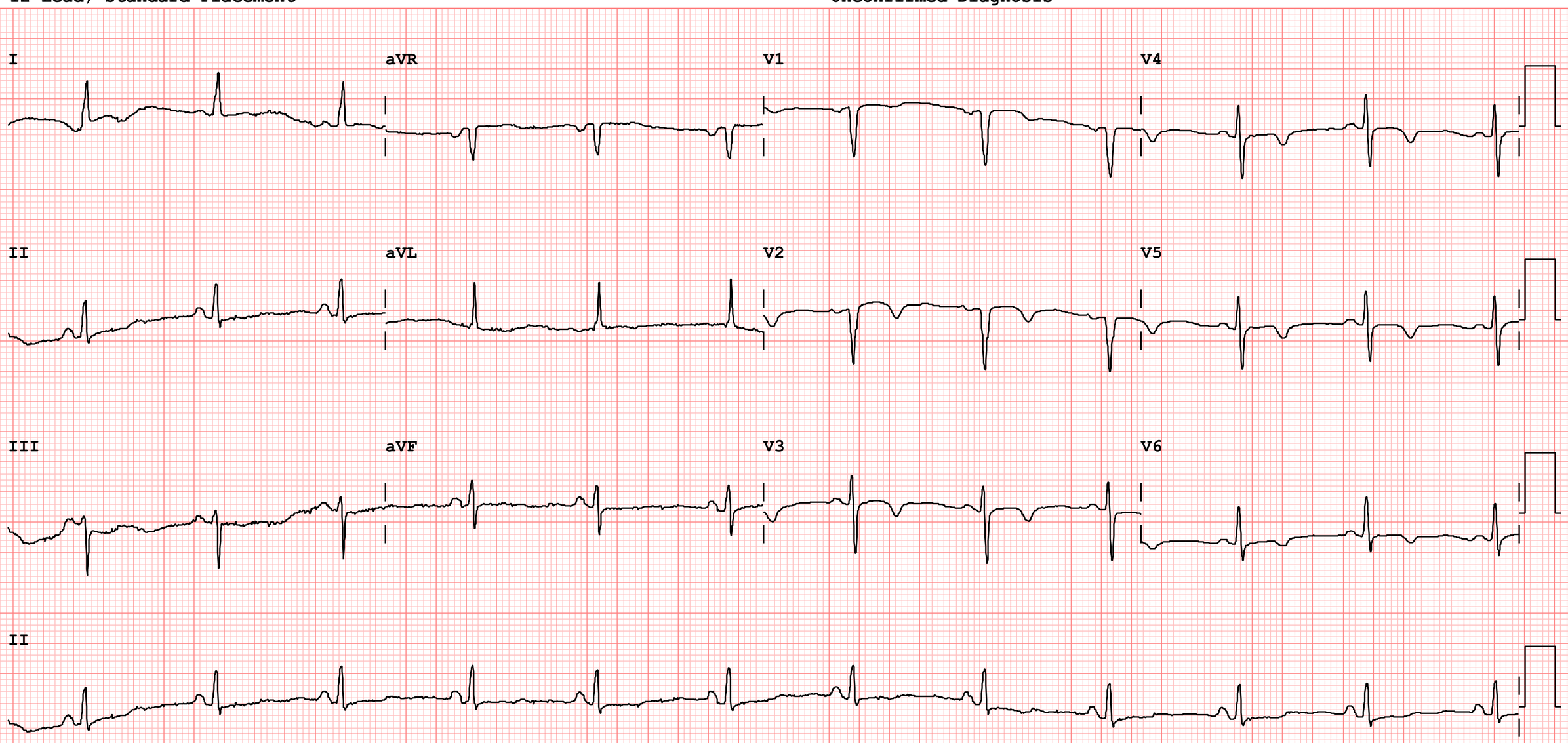
DINGARI PRIYAVATHI DEVI 10/07/2024 12:05:31

65 Years Female SRINIVASA HEART CENTRE,HNK,WGL.

| | | |
|---|---|---|
| Rate | 71 | . SINUS RHYTHM.....normal P axis, V-rate 50- 99 |
| RR | 845 | . ANTEROSEPTAL INFARCT, AGE INDETERMINATE.....Q >35mS, T neg, V1-V2 |
| PR | 136 | . LATERAL LEADS ARE ALSO INVOLVED.....lat Q or ST-T abnormalities |
| QRSD | 100 | . BASELINE WANDER IN LEAD(S) V6 |
| QT | 390 | |
| QTcB | 424 | |
| QTcF | 413 | |
| --AXIS-- | | |
| P | 62 | |
| QRS | 11 | |
| T | 161 | |

- ABNORMAL ECG -

12 Lead; Standard Placement Unconfirmed Diagnosis




Device: Speed: 25 mm/sec Limb: 10 mm/mV Chest: 10.0 mm/mV F 60~ 0.15-150 Hz 100B CL P?